

Bs Võ Ṭn Hoàng -

EMNote.org

Elbow Ossification Centers

Capitellum: **1** Y

Radial head: **3** Y

Int. epicondyle: **5** Y

Trochea: **7** Y

Olecranon: **9** Y

Ext. epicondyle: **11** Y

Mnemonic : **"CRITOE"**

M: medial / internal epicondyle
L: Lateral / external epicondyle



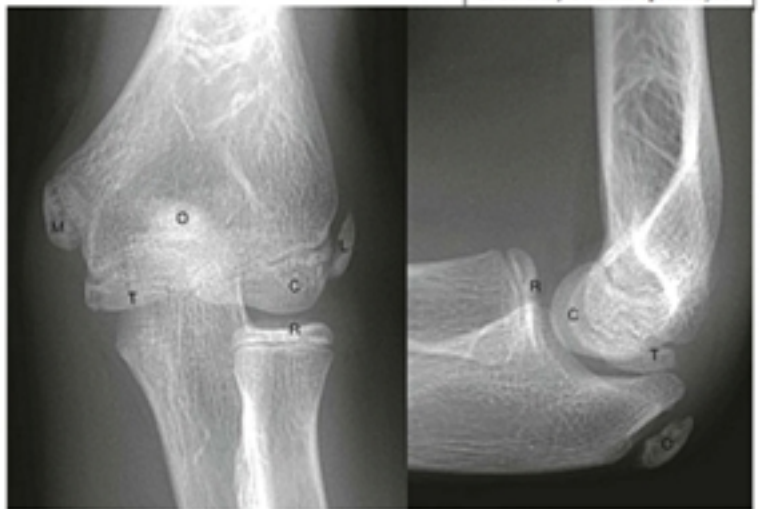

@jackcfchong

[Xem ṭi đ̣y](#)