

Bs Võ Tấn Hoàng -

EMNote.org

Elbow Ossification Centers

Capitellum: **1** Y
Radial head: **3** Y
Int. epicondyle: **5** Y
Trochea: **7** Y
Olecranon: **9** Y
Ext. epicondyle: **11** Y

Mnemonic: "CRITOE"

M: medial / internal epicondyle
L: Lateral / external epicondyle



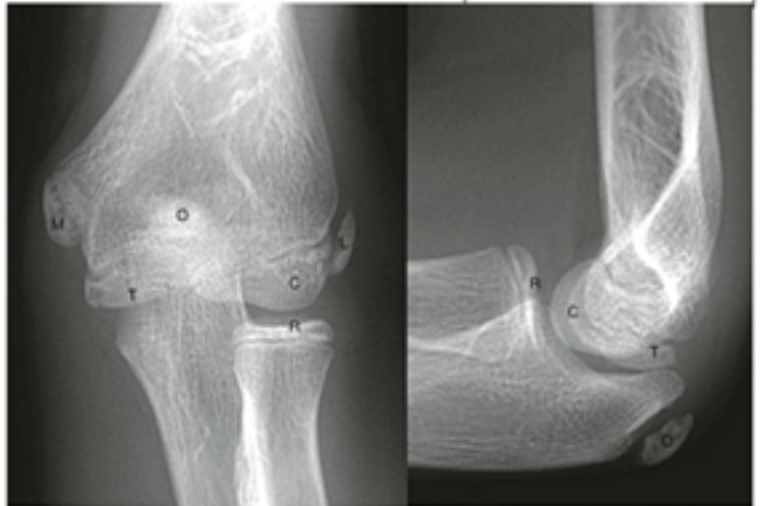

@jackcfchong

[Xem tiếp đây](#)